

La Ferme aux Cerfs, Orazio de l'Isop
O
ID: 2502586500380958
Acc: 19feb8f1aca

Pied Profil Antérieur G

Nicolas DELALANDE Clinique Vétérinaire De L'escotais
Ref: / Perf:
Study date: 10/08/2026
Study time: 14:00:36

AG

4cm

W4096 / C2048

S-Value: 146.000

FOREFOOT

Position:

1 IMA 1

Zoom factor: x0.99

AG

4cm

AD

4cm

La Ferme aux Cerfs, Orazio de l'Isop
O
ID: 2502586500360958
Acc: 19feb8flaca

Pied Profil Antérieur D

Nicolas DELALANDE Clinique Vétérinaire De L'escotais
Ref: / Perf:
Study date: 10/08/2026
Study time: 14:00:36

AD

4cm

W4096 / C2048

S-Value: 115.000

DISTALPHALANX
Position:
4 IMA 1
Zoom factor: x0.99

R

AD



4cm

PD

4cm

PD

4cm



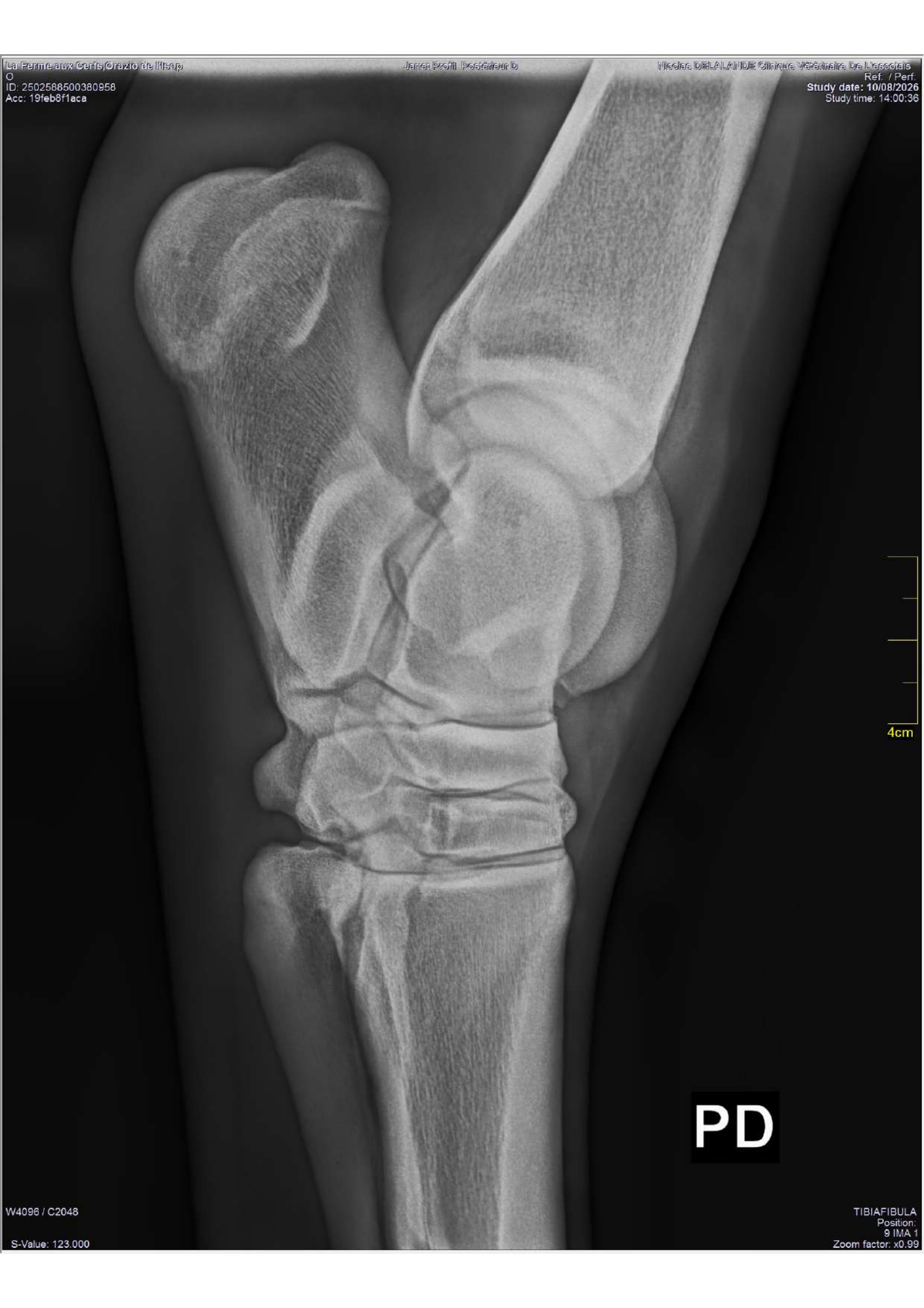

4cm

PD

PD





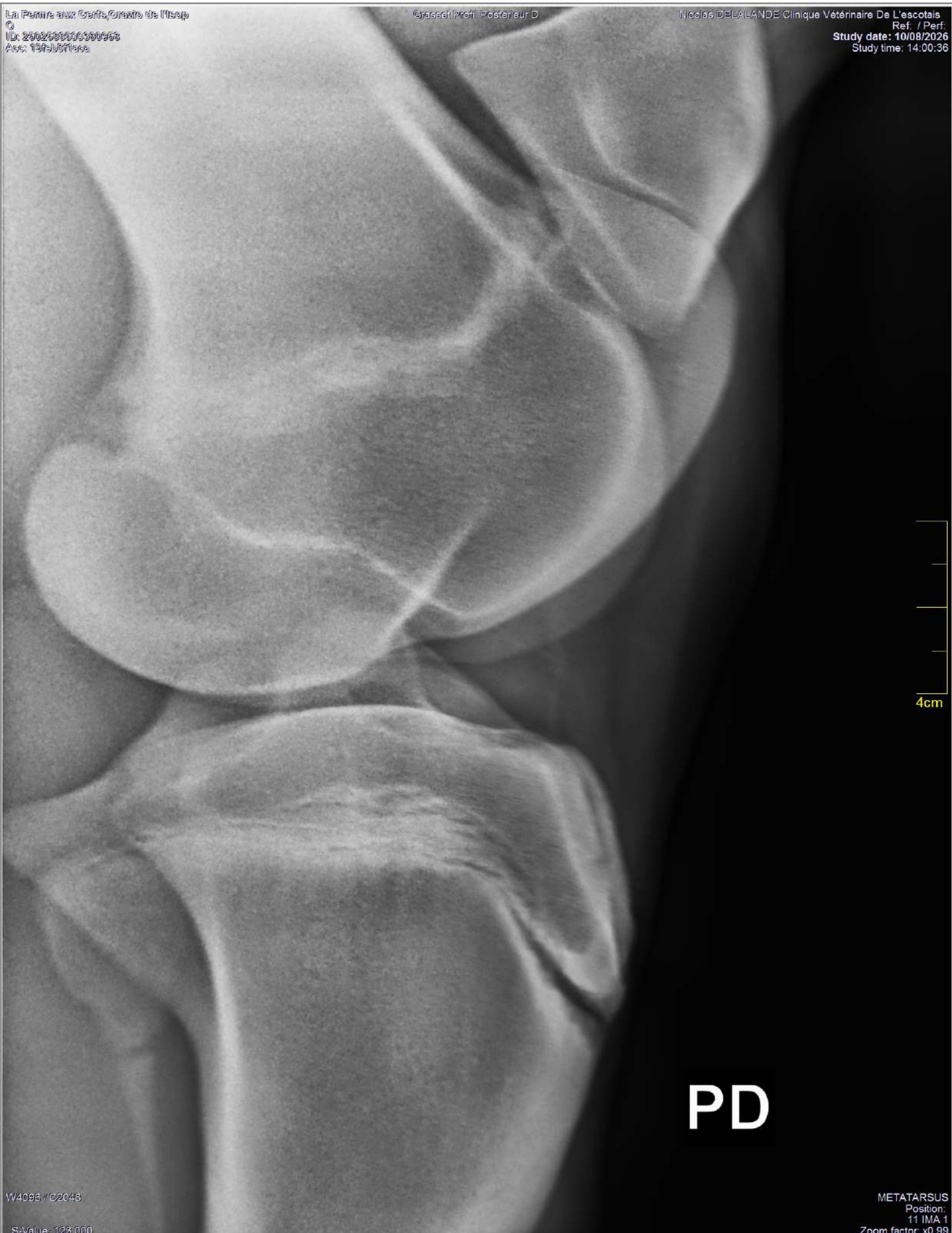

4cm

PD



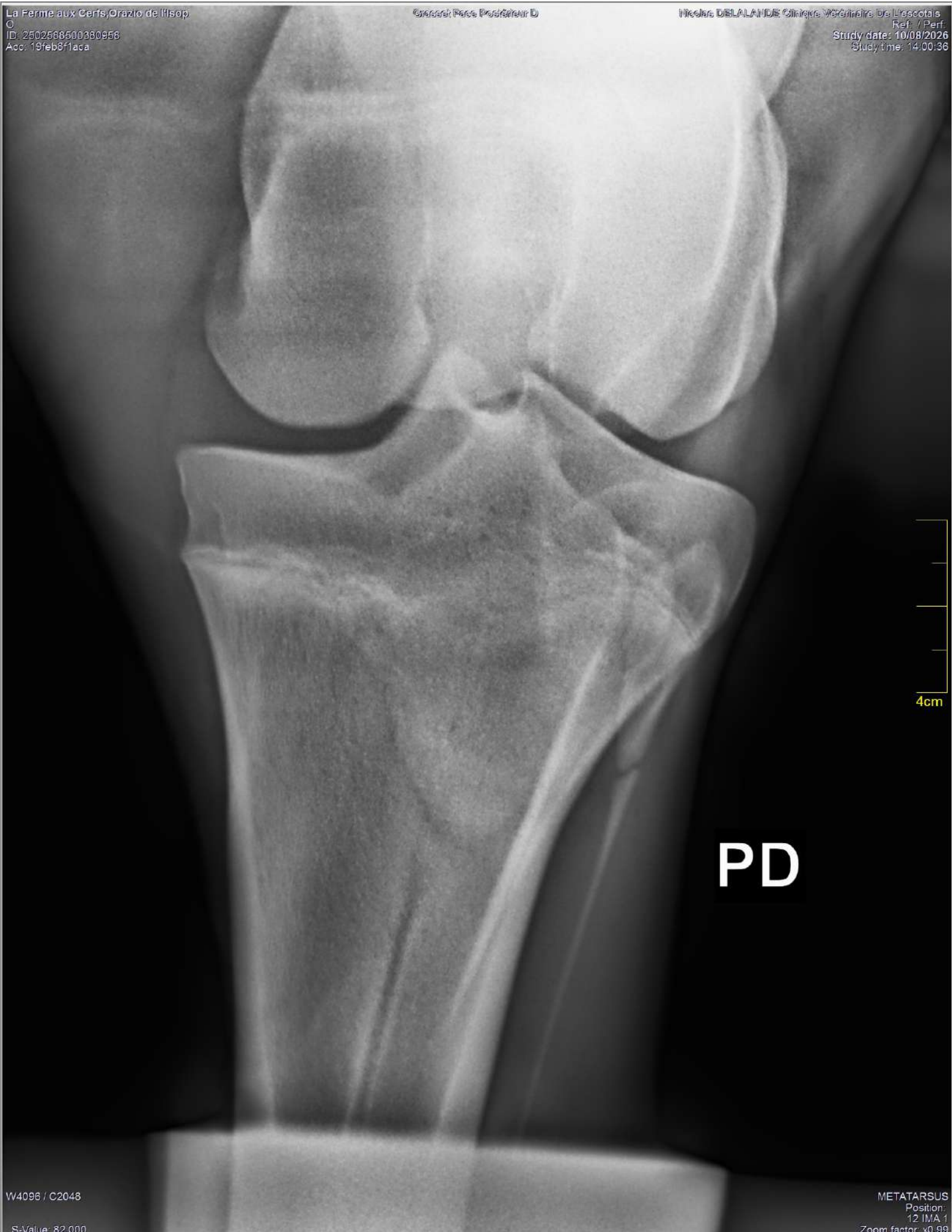

4cm

PD

La Presse Médicale, 10/08/2026
Réf. : 13/08/2026
Ass. : 13/08/2026

Gregor, Prof. P. P. P. P. P.

Nicolas DELALANDE Clinique Vétérinaire De Lescotais
Ref. : Ref.
Study date: 10/08/2026
Study time: 14:00:36



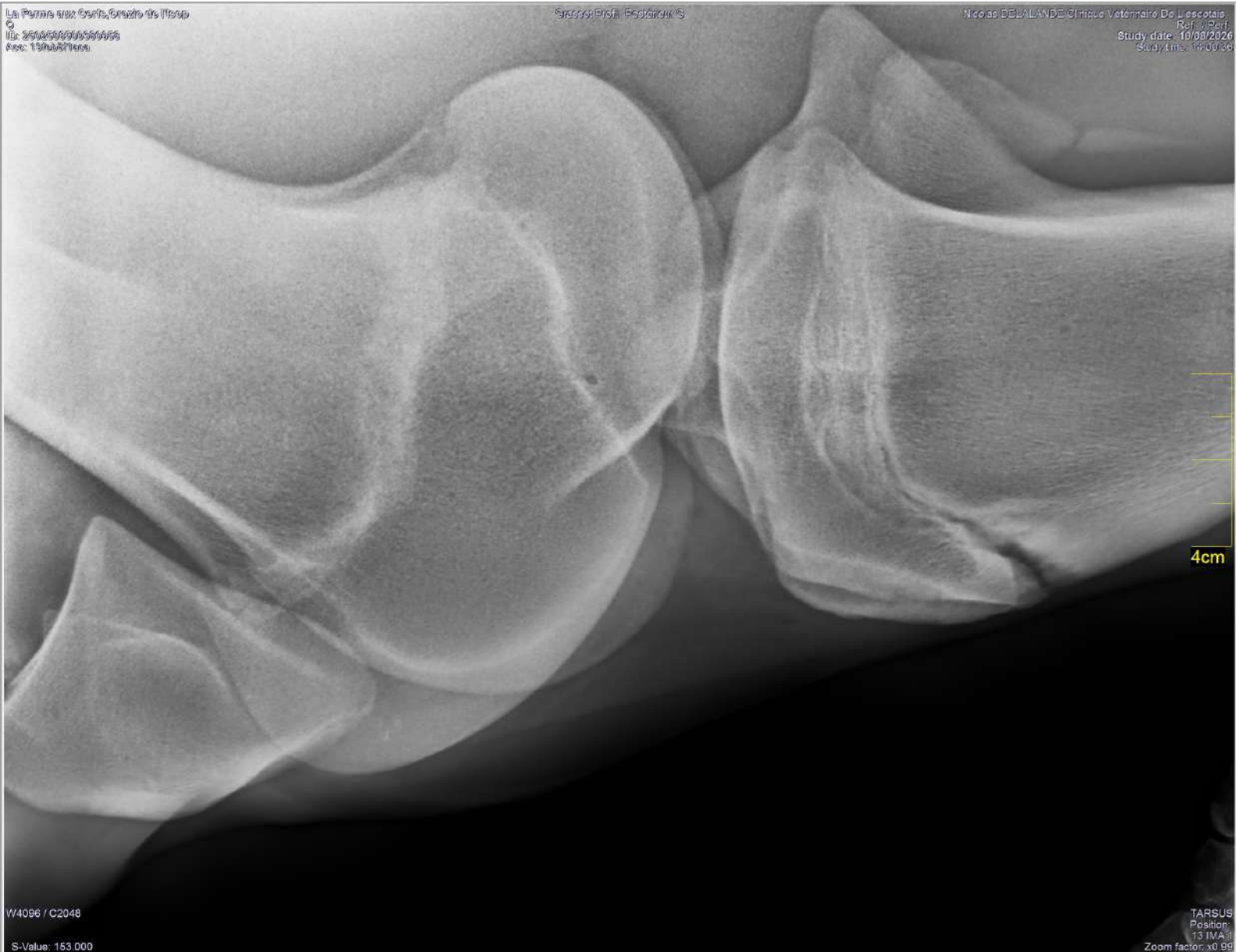

V4096 / C2048

S-Value: 153.000

TARSUS
Position:
13 IMA
Zoom factor: x0.99



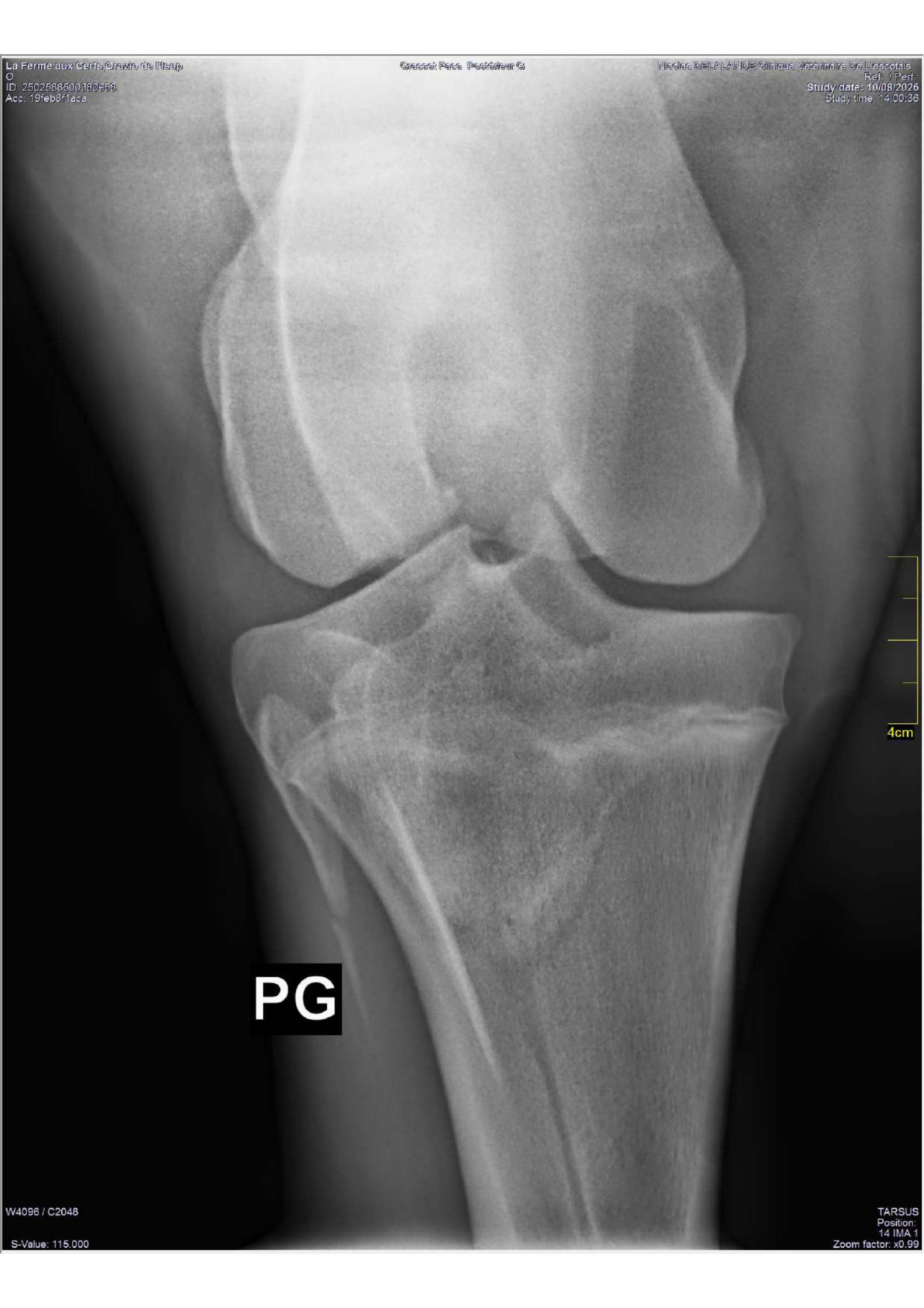

PG



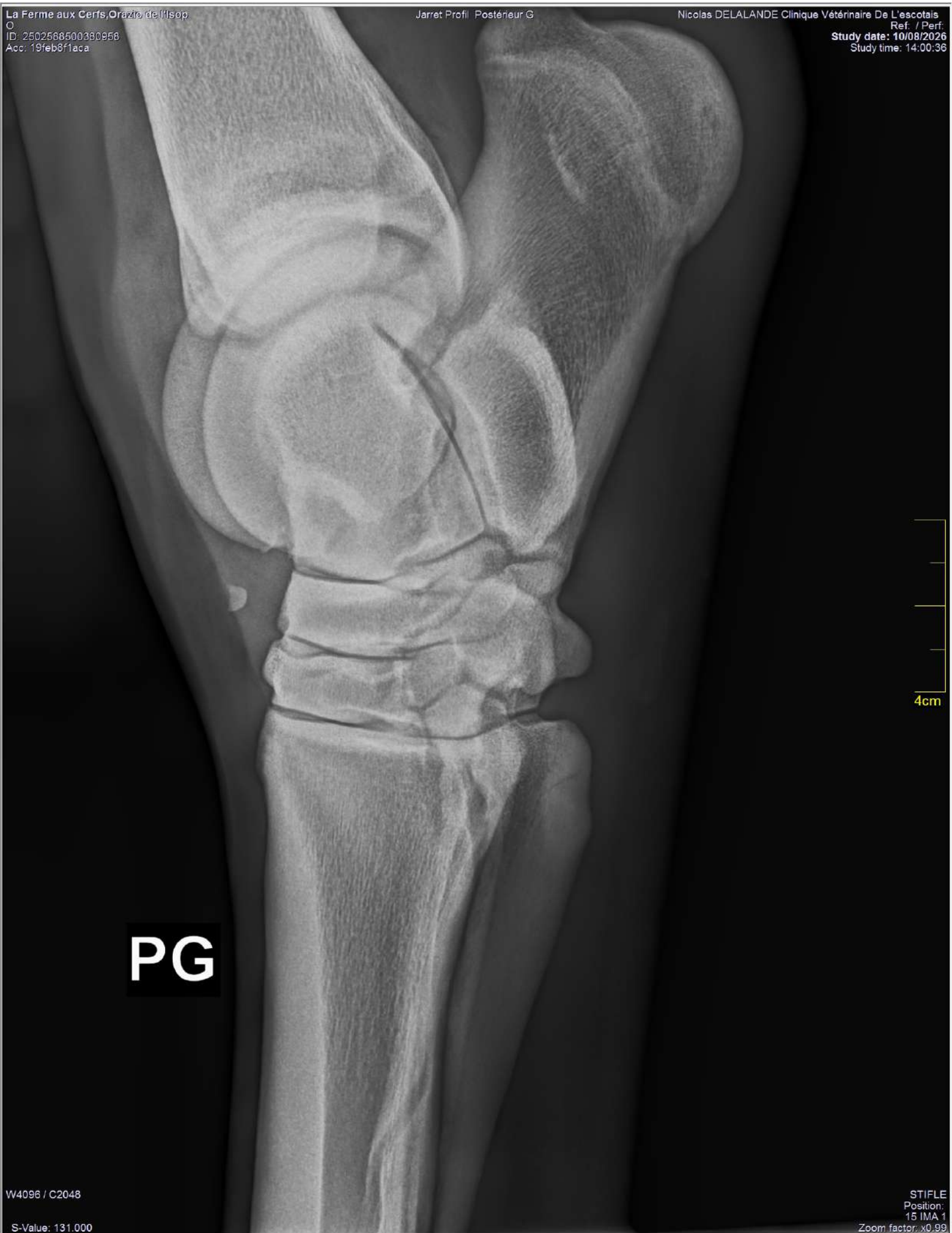

PG

4cm



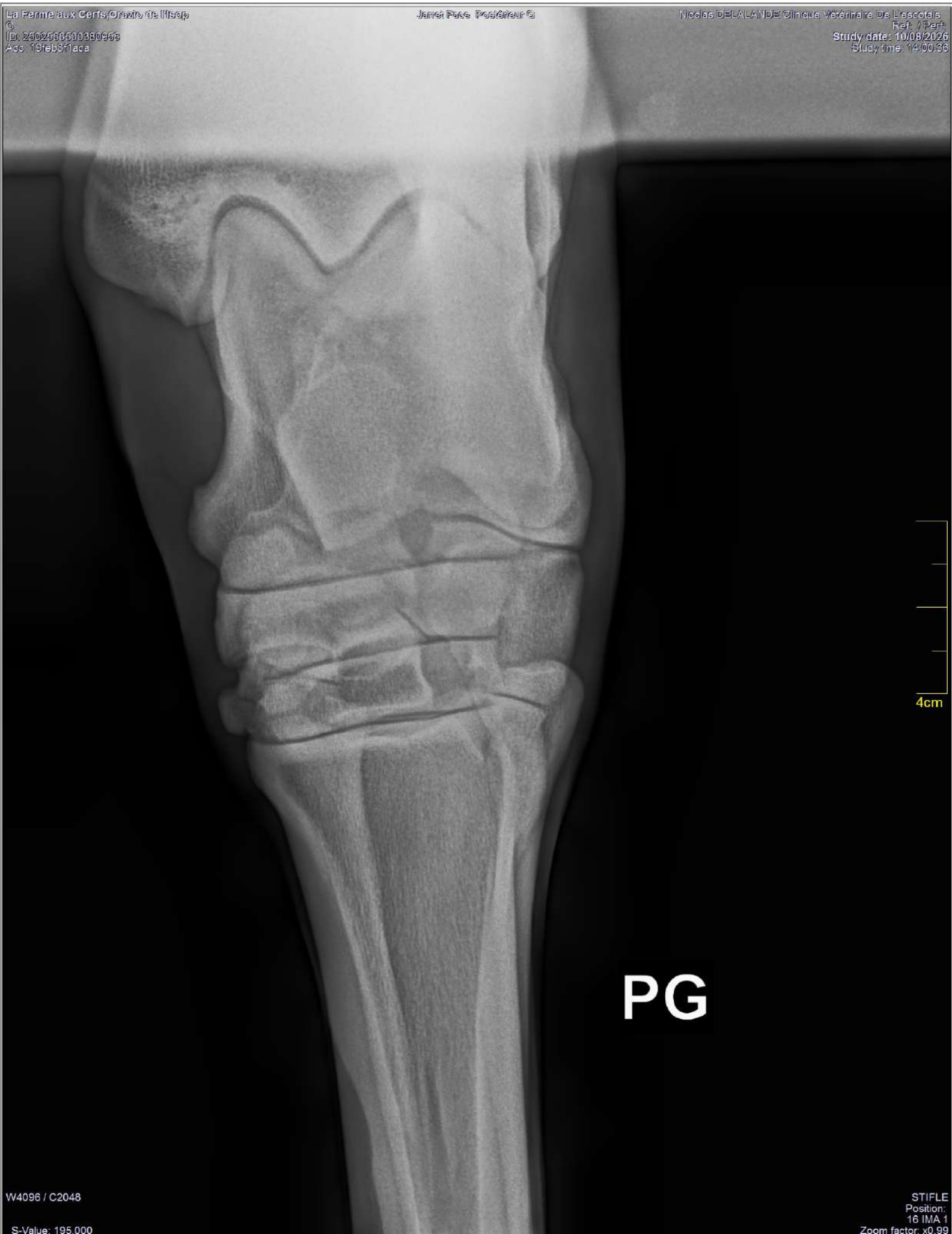

4cm

PG

PG

4cm

PG

4cm

AG



AG



4cm



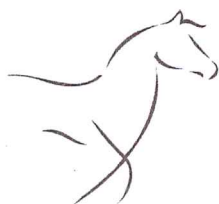

Clinique Vétérinaire de l'Escotais

ZA les Nongrenières
37360 NEUILLÉ-PONT-PIERRE
Tél. : 02 47 24 32 11
www.veto-escotais.fr

Bien-être . Performances . Longévité

X-ray assessment

Owner : La Vallée des Cerfs

Horse : ORAZIO DE L'ISOP (250258500380958)

Date : 10.08.2026

Reason : Summary of 20 X-rays

	L	FORELIMBS	R
FEET			
Distal sesam. bone	Nothing to report	Nothing to report	
Pedal Bone	Nothing to report	Nothing to report	
DIP	Nothing to report	Nothing to report	
Other	Nothing to report	Nothing to report	
PIP (pastern)	Nothing to report	Nothing to report	
McPA (fetlock)	Nothing to report	Nothing to report	
Dorsal			
Plantary	Unsolicited	Unsolicited	

HINDLIMBS

FOOT	Nothing to report	Nothing to report
PIP (pastern)	Nothing to report	Nothing to report
McPA (fetlock)	Nothing to report	Nothing to report
Dorsal		
Plantary	Nothing to report	Nothing to report
TARSUS (hock)	Nothing to report	Nothing to report
Proximal		
Distal	Remodeling of the medial border of the tarsal bone (to be verified).	Nothing to report
STIFLE	Nothing to report	Nothing to report
Fem. Pat. Art.		
Fem. Tib. Art.	Nothing to report	Nothing to report

I remain at your disposal for any information.

Cordially, Nicolas Delalande, DVM.



Clinique Vétérinaire de l'Escotais

ZA les Nongrenières
37360 NEUILLÉ-PONT-PIERRE
Tél. : 02 47 24 32 11
www.veto-escotais.fr

Certificat de bonne santé

Date de l'examen : 10.08.2028

Lieu de l'examen : Luchapt

Nom équidé : **Orazio de l'Isop**
Identification : 250258500380958

Je soussignée Dr Vet Nicolas Dellande atteste que l'équidé décrit ci-dessus ne présente pas de signe de maladie infectieuse ce jour que son examen médical de base (cœur, poumons, yeux, inspection) est bon.

Date, cachet + signature :

10.08.2028

Docteur Nicolas DELALANDE
Clinique Vétérinaire
Z.A. Les Nongrenières
37360 NEUILLÉ-PONT-PIERRE
N° Ordre 18309